LETTER TO THE EDITOR

BYPASSING THE CHALLENGES OF LOWER-LIMB ELECTROMYOGRAPHY BY USING ULTRASONOGRAPHY: ANATOMUS-II

Electrodiagnostic studies are the gold-standard evaluation tools for peripheral nerve entrapment syndromes. However, although they can indirectly localize the site of injury (through physiological data), they cannot provide morphological confirmation as do other imaging methods (1). Furthermore, during lower limb diagnostics in particular, electrophysiologists may encounter various challenges concerning certain entrapment syndromes, e.g. meralgia paraesthetica, tarsal tunnel syndrome, Morton's neuroma. In addition, technical difficulties during sensory evaluations with surface electrodes (even with near-nerve needle techniques) may overwhelm the diagnostics (2–5). In this case, ultrasound appears to be a very convenient, real-time imaging tool, whereby it is practical for the physician to scan several peripheral nerves immediately after medical/ physical examination of the patient. In addition, in the aforementioned challenging cases, it becomes a powerful diagnostic tool rather than merely an adjunct to electrodiagnostics. With ultrasound, one can morphologically confirm entrapment, uncover the underlying cause of injury, precisely guide onward intervention (injection/surgery), and follow up the injury (1).

Thus, having organized study of the upper limb in 2012 (6), in a similar workshop in 2013 we studied the lower limb nerves in parallel sessions using cadavers and ultrasound (Fig. 1). This time we included in-depth electrophysiological discussion

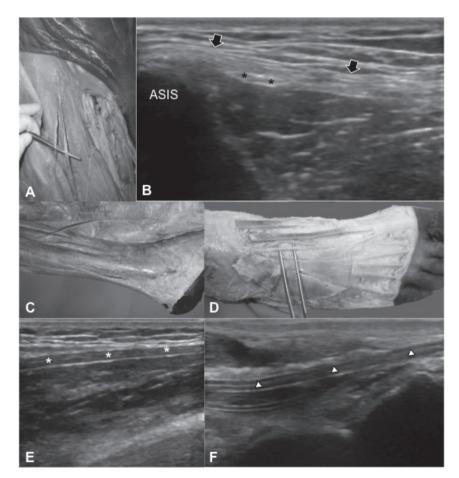

Fig. 1. Anatomical dissections and their corresponding ultrasound images for (A, B) lateral femoral cutaneous, (C, E) superficial and (D, F) deep peroneal nerves. (A) Lateral femoral cutaneous nerve is shown distal to its bifurcation in the inguinal region lateral to the femoral nerve and vessels. (B) On ultrasound imaging (axial view), the nerve is visualized as two fascicles (black asterisks) next to the anterior superior iliac spine (ASIS) at the level of the inguinal ligament (black arrows) before its bifurcation. (C) Superficial peroneal nerve is shown to become more superficial distally innervating the (reflected) skin. (D) The distal end of the deep peroneal nerve is shown on the dorsum of foot. (E) On ultrasound imaging (longitudinal view), the nerve (white asterisks) is visualized as a hypoechoic tubular structure. (F) On ultrasound imaging (longitudinal view), the nerve (white arrowheads) is visualized as a tubular structure within the muscles (on the left side) and very superficial distally (on the right side).

regarding the above-mentioned entrapment syndromes, and tried to determine how diagnostic challenges can be overcome.

In addition to entrapment syndromes, the other important issue is that of nerve blocks. In rehabilitation settings, such interventions are performed for neuralgia, muscle spasticity, diagnosis/treatment of painful joint conditions, and surgery. Due to the anatomical variability of the nerves, such procedures are technically difficult and their success rates using anatomical landmarks are suboptimal (7). Guidance using high-dose radiation (computed tomography, fluoroscopy) does not fall within the scope of this paper; however, our answer to the question as regards the comparison of ultrasound vs stimulator-guided nerve blocks would be "seeing is believing". It is possible to decrease both the amount of local anesthetic and the onset of the anesthetic block (time interval between application and block occurence) and it is possible to avoid intravascular injections (7-9).

Overall, ultrasound is a practical and cost-effective imaging method for the management of peripheral nerve pathologies. We believe that it is the superiority of physiatrists to have the opportunity to perform ultrasound together with electromyography and this will lead to the best diagnoses in these patients.

REFERENCES

- 1. Kara M, Özçakar L, De Muynck M, Tok F, Vanderstraeten G. Musculoskeletal ultrasound for peripheral nerve lesions. Eur J Phys Rehabil Med 2012; 48: 665-674.
- 2. Park TA, Del Toro DR. Electrodiagnostic evaluation of the foot. Phys Med Rehabil Clin N Am 1998; 9: 871-896.

- 3. Oh SJ, Demirci M, Dajani B, Melo AC, Claussen GC. Distal sensory nevre conduction of the superficial peroneal nerve: new method and its clinical application. Muscle Nerve 2001; 24: 689-694.
- 4. Seror P, Seror R. Meralgia paresthetica: clinical and electrophysiological diagnosis in 120 cases. Muscle Nerve 2006; 33: 650.
- 5. Cordato DJ, Yiannikas C, Stroud J, Halpern JP, Schwartz RS, Akbunar M, et al. Evoked potentials elicited by stimulation of the lateral and anterior femoral cutaneous nerves in meralgia paresthetica. Muscle Nerve 2004; 29: 139-142.
- 6. Ozcakar L, Yalcin B, Kara M, Yalcin E, Tiftik T, Gülbar S, et al. AnatoMUS-I: ultrasonographic imaging of the peripheral nerves of the upper limb. J Rehabil Med 2012; 44: 381-382.
- 7. Kim JE, Lee SG, Kim EJ, Min BW, Ban JS, Lee JH. Ultrasoundguided lateral femoral cutaneous nerve block in meralgia paresthetica. Korean J Pain 2011; 24: 115-118.
- 8. Soong J, Schafhalter-Zoppoth I, Gray AT. Sonographic imaging of the obturator nerve for regional block. Reg Anesth Pain Med 2007; 32: 146-151
- 9. Sinha SK, Abrams JH, Houle TT, Weller RS. Ultrasound-guided obturator nerve block: an interfascial injection approach without nerve stimulation. Reg Anesth Pain Med 2009; 34: 261-264.

Accepted Apr 23, 2013; Epub ahead of print May 16, 2013

Levent Özcakar, MD¹, Murat Kara, MD², Bülent Yalçın, MD³, Elif Yalçın, MD², Tülay Tiftik, MD², Sedat Develi, MD³ and Fatih Yazar, MD³

From the ¹Hacettepe University Medical School, Department of Physical and Rehabilitation Medicine, ²Ankara Physical and Rehabilitation Medicine Training and Research

Hospital and ³Gülhane Military Medical Academy, Faculty of Medicine, Department of Anatomy, Ankara, Turkey.

E-mail: lozcakar@yahoo.com